

PHOTOGRAPHIC WOUND DOCUMENTATION

PHOTO

Position Corners of Photograph
In Slots

Photo Taken By: _____ Date: _____

LOCATION (Anatomical Site): _____

Circle Wound Location

WOUND TYPE ("✓" below):

- ☐ Pressure Injury: Stage ☐ 1 ☐ 2 ☐ 3 ☐ 4
☐ Arterial ☐ Venous ☐ Diabetic ☐ Surgical ☐ Deep Tissue Injury
☐ Other: _____

Size (cm) (LxW): _____

Depth (cm): _____

Tunneling (cm): _____

Undermining (cm): _____

Date first observed: _____

Granulation %: _____

EXUDATE:

- Odor: ☐ None ☐ Slight ☐ Moderate ☐ Foul
 Type: ☐ None ☐ Bloody ☐ Serosanguineous ☐ Purulent/Foul
 Amt: ☐ None ☐ Scant ☐ Small ☐ Moderate ☐ Large ☐ Copious

WOUND BED:

- ☐ Normal for skin ☐ Slough
☐ Pink/beefy red tissue ☐ Black/brown (eschar)
☐ Granulation tissue

SURROUNDING SKIN COLOR:

- ☐ Normal for skin ☐ White/gray pallor
☐ Pink ☐ Dark red/purple
☐ Bright red ☐ Black/brown

WOUND EDGES/SURROUNDING TISSUE:

- ☐ Normal for skin ☐ Hardness/induration
☐ Peripheral tissue edema ☐ Rolled edges
☐ Maceration



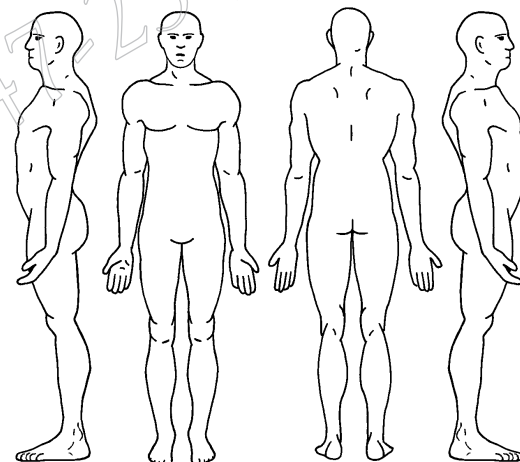

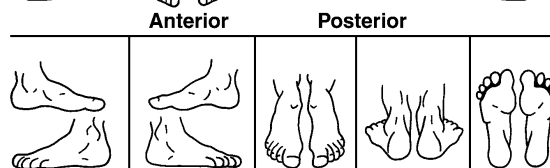

Nurse's Signature: _____ Date: _____

NAME—Last First Middle Attending Physician Record No. Room/Bed